

# Muscles of the Arm

دكتور محمد كريم الموسوي

\*\*\*\*\*

## Anterior Compartment

### \*Biceps brachii (Long head, Short head)

-**Function:** Supinator of forearm and flexor of elbow joint; weak flexor of shoulder joint.



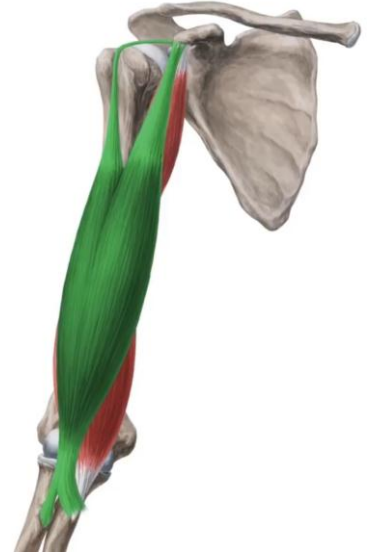

### \*Coracobrachialis

-**Function:** Flexes arm and also weak adductor.



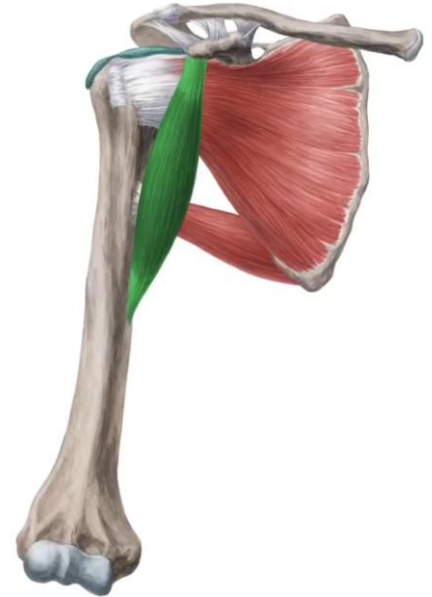

### \*Brachialis

-**Function:** Flexor of elbow joint.



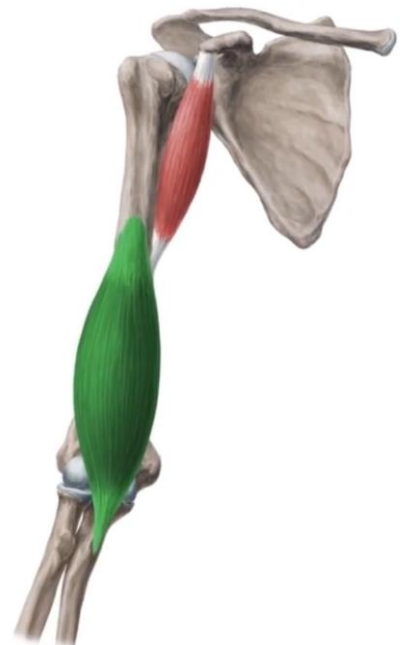

## Posterior Compartment

\***Triceps** (Long head, Lateral head, Medial head)

-**Function:** Extensor of elbow joint

